ViewFlex[™] Xtra ICE Catheter

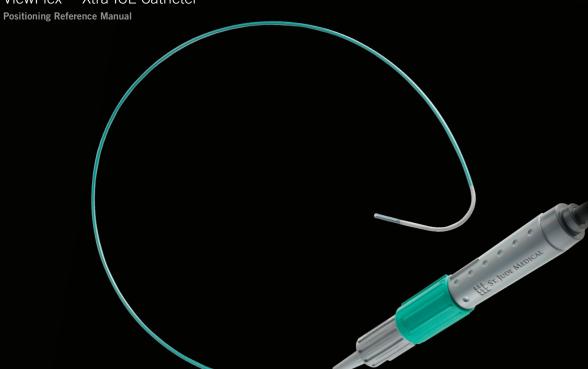



ViewFlex™ Xtra ICE Catheter

The ViewFlex Xtra ICE Catheter, which is compatible with the ViewMate™ Z and ViewMate™ II ultrasound consoles, provides visualization of cardiac structures and blood flow within the heart during electrophysiology and interventional cardiology procedures. This "Positioning Reference Manual" can be used as a guide to understanding the technique of ICE imaging.

The diagrams and ultrasound images represented in the following text display the approximate cardiac anatomy seen during a typical ICE overview of the heart. Precise movements in catheter angulations and rotations, for a specific view, may differ with individual cardiac anatomy.

Index

- 1. Eustachian Ridge
- 2. Home View
- 3. Aorta, Right Ventricular Outflow Tract
- 4. Coronary Sinus
- 5. Intra-Atrial Septum, Fossa Ovalis
- 6. Mitral Valve, Left Atrial Appendage
- 7. Left Pulmonary Veins
- 8. Right Pulmonary Veins
- 9. Superior Vena Cava, Right Atrium
- 10. Left Ventricle Long Axis

Eustachian Ridge

• As the ICE catheter enters the right atrium, the eustachian ridge is the first anatomical structure that can be visualized.

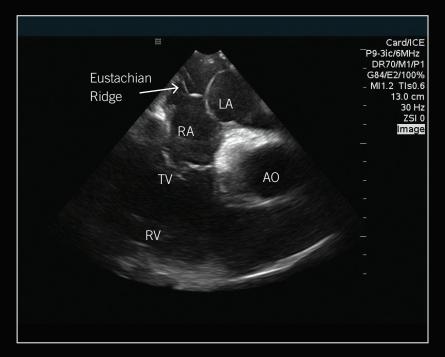

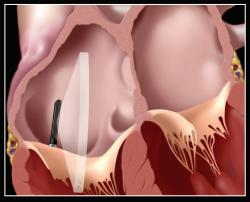

Orientation

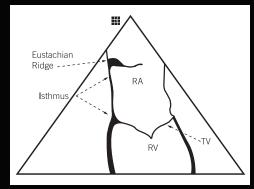

Home View

- Continue advancing the catheter to the level of the mid-right atrium
- The ultrasound array should be facing anteriorly
- There is no flexion on the catheter

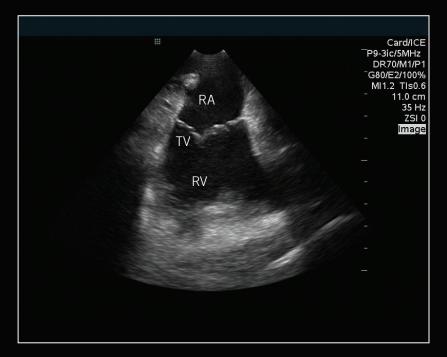

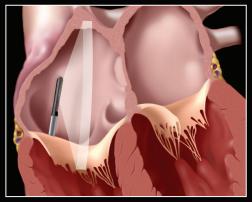

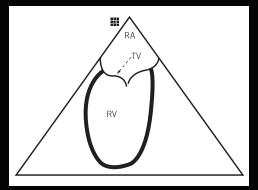

Aorta, Right Ventricular Outflow Tract

- From the "Home View," rotate the catheter clockwise
- No flexion on the catheter is necessary

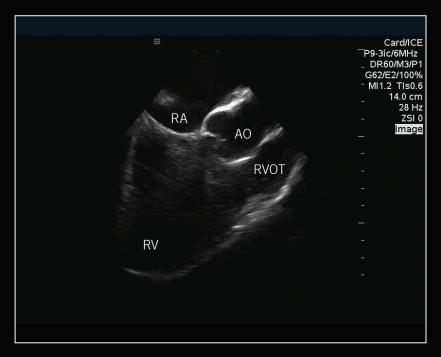

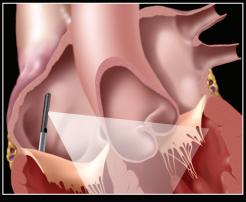

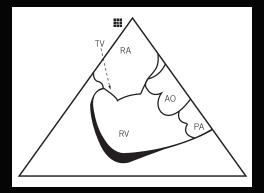

Coronary Sinus

 Gradually rotate the catheter clockwise to visualize the ostium of the coronary sinus

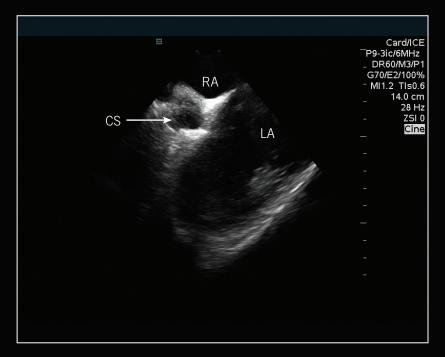

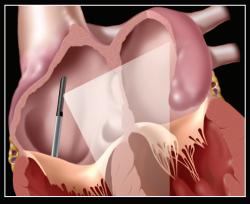

Orientation

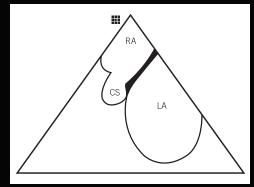

Intra-atrial Septum, Fossa Ovalis

- Rotate the catheter clockwise
- Posterior flexion can be used if necessary to view more of the right atrium

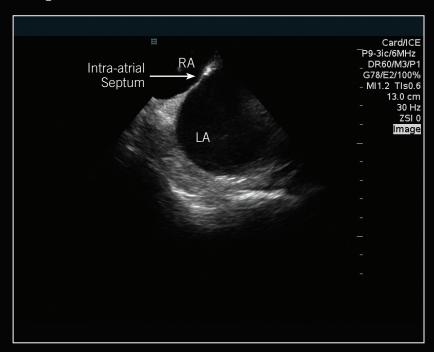

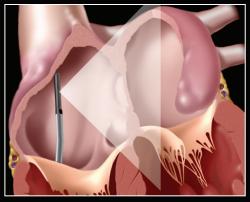

Orientation

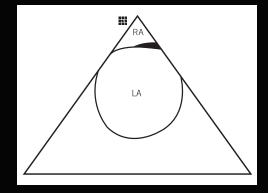

Mitral Valve, Left Atrial Appendage

• From the "Intra-atrial Septum View," gradually rotate the catheter clockwise

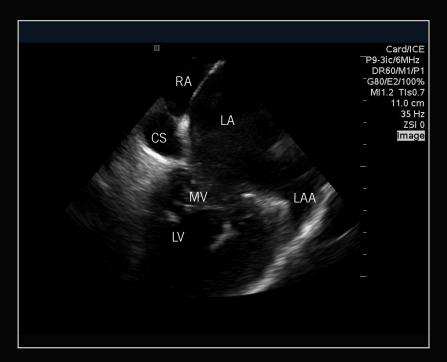

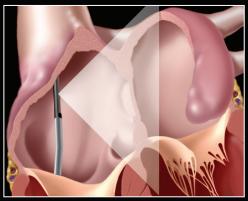

Orientation

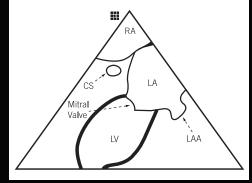

Left Pulmonary Veins

- From the "Left Atrial Appendage View," slightly rotate the catheter clockwise
- Color Doppler can be used to identify the left pulmonary veins

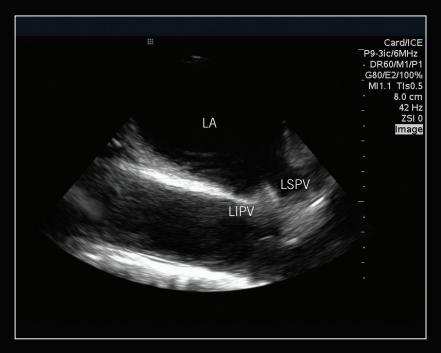

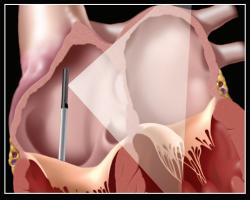

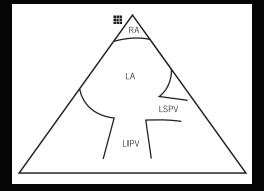

Right Pulmonary Veins

- Rotate the catheter clockwise past the left pulmonary veins
- Advance the catheter slightly to obtain a better view of the right pulmonary veins

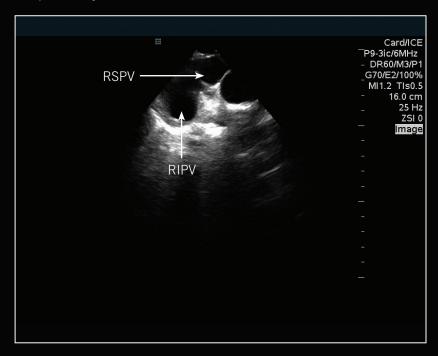

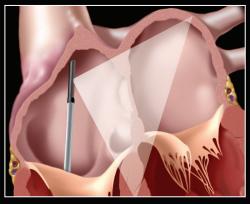

Orientation

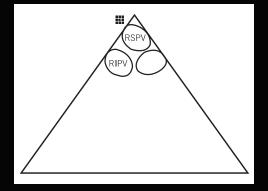

Superior Vena Cava, Right Atrium

- Place the catheter in the mid-right atrium
- Flex the catheter posteriorly
- If necessary, rotate the catheter counter-clockwise to obtain a better view of the superior vena cava and right atrium

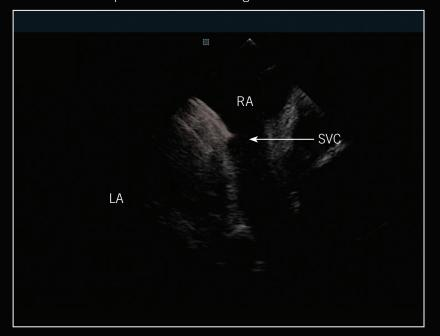

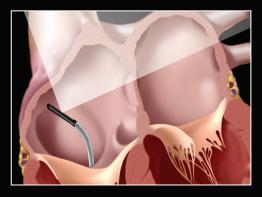

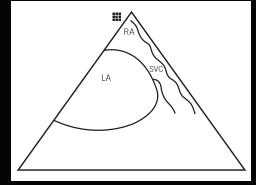

Left Ventricle Long Axis

- Re-establish Home View
- Once the tricuspid valve is clearly visible, flex the catheter anteriorly (toward tricuspid valve)
- Utilizing fluoroscopy and ultrasound, advance the catheter past the tricuspid valve annulus into the right ventricle and then remove anterior flexion
- Rotate the catheter clockwise until the intraventricular septum comes into view

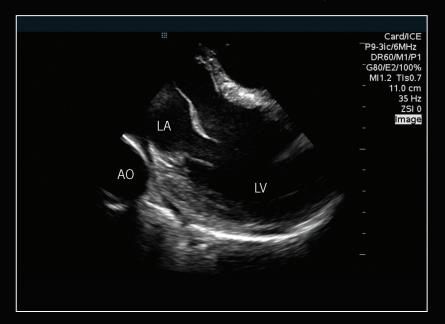

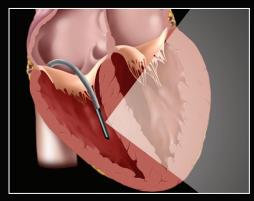

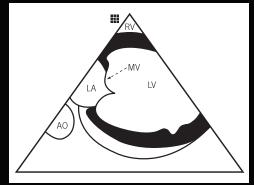

ATRIAL FIBRILLATION

CARDIAC RHYTHM MANAGEMENT

CARDIOVASCUI AR

NEUROMODULATION

Global Headquarters

One St. Jude Medical Drive St. Paul, Minnesota 55117 LISA

+1 651 756 2000

+1 651 756 3301 Fax

St. Jude Medical Coordination Center BVBA The Corporate Village

Da Vincilaan 11 Box F1 1935 Zaventem Belgium

+32 2 774 68 11 +32 2 772 83 84 Fax

Atrial Fibrillation Division

One St. Jude Medical Drive St. Paul, Minnesota 55117 LISA

+1 651 756 2000 +1 651 756 3301 Fax

St. Jude Medical Brazil Ltda.

Rua Frei Caneca, 1380 7° an 9° andares 01307-002 - São Paulo (SP) Brazil +55 11 5080 5400 +55 11 5080 5423 Fax

U.S. Division

6300 Bee Cave Road Bldg. Two, Suite 100 Austin, TX 78746 USA +1 512 286 4000 +1 512 732 2418 Fax

St. Jude Medical (Hong Kong) Ltd.

Suite 1608, 16/F Exchange Tower 33 Wang Chiu Road Kowloon Bay Kowloon Hong Kong SAR +852 2996 7688 +852 2956 0622 Fax

SJMprofessional.com



Rx Only

Brief Summary: Please review the Instructions for Use prior to using these devices for a complete listing of indications, contraindications, warnings, precautions, potential adverse events, and directions for use.

ViewMate II, ViewFlex, ST. JUDE MEDICAL, the nine-squares symbol and MORE CONTROL. LESS RISK, are trademarks and service marks of St. Jude Medical, Inc. and its related companies. @2012 St. Jude Medical. All Rights Reserved.

Item 100057675 Rev A